Correlation of histopathology with magnetic resonance imaging in Kienböck disease
*Takeshi Ogawa M.D., Ph.D., **Yasumasa Nishiura M.D., Ph.D., **Yuki Hara M.D.,
Ph.D., ***Yoshikazu Okamoto M.D., Ph.D., **Naoyuki Ochiai M.D., Ph.D.
* Department of Orthopaedic Surgery, Kikkoman general hospital, 100 Miyazaki, Noda,
Chiba, 278-0005, Japan
**Department of Orthopaedic Surgery, Graduate School of Comprehensive Human
Sciences, University of Tsukuba, 1-1-1 Tennodai, Tsukuba, Ibaraki, 305-8575, Japan
*** Department of Radiology, Graduate School of Comprehensive Human Sciences,
University of Tsukuba, 1-1-1 Tennodai, Tsukuba, Ibaraki, 305-8575, Japan
Corresponding author: Takeshi Ogawa, M.D. Ph.D.
Department of Orthopaedic Surgery, Kikkoman general hospital, 100 Miyazaki,
Noda-shi, Chiba 278-0005, Japan
Tel: +81-4-7123-5911. Fax: +81-4-7123-5920.
E-mail address: oga-take@pg7.so-net.ne.jp
[A running title]
Correlation of histopathology with MRI in Kienböck disease
[Key words]
Kienböck disease, histopathology, magnetic resonance imaging, lunate, bone necrosis
[Acknowledgement]
The authors thank Masayuki Noguchi, M.D., Ph.D. (Department of Pathology, Institute
of Basic Medical Science, Graduate School of Comprehensive Human Science,
University of Tsukuba, Tsukuba, Ibaraki, Japan) for the technical assistance and good advice for pathology.

#### 28 Introduction

29The treatment of Kienböck disease remains controversial; however, it is agreed that 30 early diagnosis is important.<sup>1-3</sup> Magnetic resonance imaging (MRI) of Kienböck disease 31typically gives a uniformly low signal on T1-weighted images. MRI is essential for an 32early diagnosis.<sup>4, 5</sup> However, it is difficult to understand the detail of the actual histology, 33 which can enable the selection of appropriate treatment options. Few reports have 34correlated MRI scans and histopathological appearances of biopsy specimens<sup>6, 7</sup> or 35comparisons with sagittal sections of whole lunate bones.<sup>8</sup> As compared to the 36 histological findings, low-intensity areas on MRI did not correlate closely with the 37extent of the necrotic areas and did not distinguish between new bone formation and 38granulation tissue. Moreover, Hashizume et al. said that this disagreement was due to 39 the poor quality of the MRI.<sup>8</sup> Schmitt et al. summarized the pathoanatomic processes 40 and the corresponding MRI findings in the natural course of lunate osteonecrosis.<sup>9</sup> In 41close correlation with the underlying pathoanatomic processes, 3 different signal and 42contrast enhancement patterns can be identified in lunate osteonecrosis with the use of 43contrast-enhanced, T1-weighted MRI. This imaging technique clearly shows the 44different enhancement patterns and differentiation between bone marrow edema and 45partial and complete bone marrow necrosis.<sup>9,10</sup>

46 The purpose of this study was to compare in the detail pre-surgery MRI scans with the 47 corresponding coronal sections of extirpated lunates of patients with Kienböck disease. 48 Our hypothesis is that the MRI scans taken with 47-mm microscopy surface coil are 49 reflected the histopathology of Kienböck disease.

50 Materials and methods

51 Six patients (3 men and 3 women; aged 21–64 years; average 38 years) with Kienböck

disease underwent tendon-ball replacement<sup>11</sup> or the Graner surgical procedure (lunate excision, capitate osteotomy, and intercarpal arthrodesis)<sup>12,13</sup> between 2005 and 2008 at our Hospital. Each patient was examined by radiography and MRI. Lichtman's criteria were used to identify stage 3b Kienböck disease on the x-ray.

MRI was performed within 1 month before surgery using a 1.5-T system (Gyroscan NT 5657Intera; Phillips Medical Systems, Best, The Netherlands). Coronal 2-dimensional proton-density weighted (PDW) ( T1-weighted) (repetition time [TR][msec]/echo time 5859[TE][msec] = 1697-1852/17.0) images, and fast-field echo (FFE)( T2-weighted) (TR/TE 60 = 392-396/13.8-14.0 images of the wrist were acquired using a 47-mm microscopy 61surface coil (Philips Medical Systems, Best, The Netherlands). The microscopy coil is 62 intended for a range of applications requiring a small field of view while maintaining a 63 high signal-to-noise ratio and is well suited to exame small anatomical lesions. The slice 64 thickness was 1.5-mm, and the slice interval was 0.1-mm with a field of view of 6550-mm.<sup>14,15</sup> Under these conditions, the lunate bones were imaged in 8 slices of the 66 coronal view. A radiologist (Y.O.) and the author (T.O.) observed all preparations and 67 evaluated the images.

68 The whole lunate bones were extirpated during replacement surgery and were fixed in 69 a 10% buffered neutral formalin solution (Wako®, Osaka, Japan). After decalcification 70in 0.5 M EDTA, 0.1 M Tris and NaOH for 4 months, the samples were embedded in 71paraffin. The decalcified whole lunates were sectioned roughly into 8 coronal specimens 72(Fig. 1) correlating with the coronal MRI and were stained with hematoxylin-eosin. 73Given that a long axis of the lunate was about 20mm, the width of 8 coronal specimens 74was about 2mm. Since the slice thickness of MRI was 1.5mm, the error was presumed to 75be up to about 1mm.

76Assessment points of histopathological osteonecrosis included observations of empty 77 lacunae, fatty marrow, and vascular structures, and the findings were compared with 78the signal levels of the PDW- and FFE-coronal MRI at the same slice levels. The author 79 (T.O.) and another researcher (Y.H.) familiar with histopathological evaluations made 80 the histological observations of the slices. In total, 8 views from the MRI and 8 slices of 81 the histopathological specimens that were similar in shape macroscopically were 82 compared by the author (T.O.) with regards to the assessment points of 83 histopathological osteonecrosis.

84

#### 85 Results

86 Generally, PDW images of normal lunates exhibit high signal intensities, whereas FFE 87 images exhibit intermediate intensities.<sup>7</sup> In comparison, the PDW images of the necrotic 88 lunate in this study demonstrated lower signal intensities, and the FFE images 89 exhibited higher or lower intensities .16 The overall MRI and histopathological 90 observations of each diseased lunate are shown in Table 1. Sagittal diagrams include 91images taken from the central part of the coronal view (Fig. 2). Histopathological 92analyses revealed disrupted trabecular and degraded fatty marrows towards the center 93of the lunates. However, on the dorsal and palmar aspects of the lunates, the trabecular 94structures, fatty marrows, and blood vessels appeared normal. Likewise, the palmar 95and dorsal aspects of the lunates maintained near-normal intensities as observed in the 96 PDW images.

97 The pre-surgical MRI and histopathological images of a representative case are shown
98 Figure 3. Towards the center of the lunate, the signal intensity of the PDW images was
99 reduced, and segmented trabecular structures were observed in the corresponding

100histopathological views. The details of a representative slice level are shown (Fig. 3c, k, 101 s). Within the solid outline (Fig. 4, upper row), the region appeared nearly normal 102histopathologically because we could observe trabecular structures and fatty marrow 103 (Fig. 4a). This region also exhibited high intensity PDW images and moderate intensity 104 FFE images. Furthermore, the observed signal was equal to the signal of the normal 105osseous tissue in the MRI. Conversely, within the dotted outline (Fig. 4, upper row), the 106 region was filled with fibrous granular tissue and blood vessels, and no fatty marrow or 107 osteocyte nuclei were observed histopathologically (Fig. 4b). This region also exhibited 108slightly low intensity PDW images and high intensity FFE images. In all specimens, we 109 observed a signal change on the MRI, as well as changes in the histopathology. In the 110 dorsal distal region (Fig. 3a, i, q), near-normal signal intensities were observed on the 111 MRI, and normal trabecular structures were observed in the histopathological analyses, 112including osteocyte nuclei, fatty marrow, and blood vessels. This region also exhibited 113high intensity PDW images and intermediate intensity FFE images (Fig. 3a, i, q). In the 114 volar 1/3 area (Fig. 3f, n, v) of the lunate, there were fibrous granular tissues and blood 115vessels but an absence of fatty marrow, and this area exhibited low intensity PDW 116 images and high intensity FFE images.

Of the 6 patients having Kienböck disease (stage 3b), osteocyte nuclei, fatty marrow, and blood vessels were present within the corresponding high intensity areas of the PDW images. In the low intensity areas of the PDWs, osteocyte nuclei and fatty marrow were absent, and blood vessels were only present in some of the histopathological findings. The intensities of the FFE images and the histopathological findings did not always correlate (Table 2).

#### 124 **Discussion**

125In normal bone, T1-weighted MRI images have a high signal, and T2-weighted MRI 126images show an intermediate signal. However, in the early stages of osteonecrosis, 127 T1-weighted images exhibit a low signal, and T2-weighted images show a high signal. 128 This intensity change reflects a loss of fatty marrow affecting the T1 signal and possible 129edema contributing to a high signal in the T2-weighted images. In the more advanced 130 stages of osteonecrosis, T1- and T2-weighted images both show low signal intensities .<sup>16</sup> 131In the present cases, the lunate conditions were assumed to be advanced osteonecrosis 132because of stage 3b on x-ray; however, the MRI scans using a 47-mm microscopy coil 133showed a variety of focal changes.

134Desser et al. (1990) showed that MRI was able to distinguish areas of viable and 135nonviable bone within the lunate. They further demonstrated that undecalcified, 136 fluorescently-labeled histological sections of lunate biopsies exhibited tetracycline 137uptake.<sup>7</sup> Trumble et al. (1990) showed that 6 patients having a diagnosis of Kienböck 138 disease demonstrated a correlation between the loss of signal intensity on T1- and 139T2-weighted MRI images and evidence of osteonecrosis by histology. However, the 140 extent of marrow changes that must be present for signal intensity alterations in MRI 141 scans has not been determined.<sup>6</sup> Hashizume et al. (1996) histologically examined 142extracted whole lunates from 10 patients with Kienböck disease (stage 3). All of the 143patients showed a markedly decreased intensity of the lunate on MRI in sagittal T1-weighted images. In T2-weighted images, 2 cases showed complete low intensity, 144 145and 3 cases yielded diffuse images that included mixed high and low areas. MRI (T1-146 and T2-weighted images) low-intensity areas did not correlate closely with the extent of 147the necrotic areas in the histological findings and did not distinguish between new bone

formation and granulation tissue in detail. Moreover, they said that this disagreement was due to the poor quality of the MR images.<sup>8</sup> In our 6 cases, empty lacunae and a reduction of fatty marrow, but not the presence of blood vessels, correlated with the signal intensities of the PDW images taken with a 47-mm microscopy coil.

152Kienböck disease is denoted as an avascular necrosis because blood vessels are usually 153not present. In the lunates of our study, the trabecular bone structures were segmented, 154and fatty marrows were absent, which potentially allowed the formation of fibrous granulation tissues, although with the presence of blood vessels. Hashizume et al. 155(1996) reported that necrotic areas were invaded with new bone formation and 156157granulation. The necrotic tissue then changed into fibrous scar tissue and necrotic debris. Around the necrotic area, non-necrotic tissues under hypervascularized 158159conditions were reactive to the necrosis.8 Even if there are blood vessels 160 histopathologically, it is unknown whether there is effective blood flow or interosseous 161pressure when evaluated by MRI. If we can know the effective blood flow in the lunate, 162 it may be useful for selecting treatment or elucidating the etiology of Kienböck disease. 163Schmitt et al. (2007) classified 3 patterns for Kienböck disease by using 164 contrast-enhanced MRI and described this classification as the best evaluation for the 165viability of bone marrow.<sup>9</sup> Certainly, to evaluate blood flow and the bone marrow edema 166 of the lunate in detail, gadolinium enhanced MRI is necessary.

167 The absence of gadolinium enhancement in our study is a limitation. Additional
168 limitations include the small number of cases, low field strength, and minimal imaging
169 conditions.

### 171 **References**

Beredjiklian PK. Kienbock's disease. J Hand Surg 2009; 34A:167-175. 1721. 1732.Innes L, Strauch RJ. Systematic review of the treatment of Kienbock's disease 174in its early and late stages. J Hand Surg Am 2010; 35:713-7, 17 e1-4. 3. Squitieri L, Petruska E, Chung KC. Publication bias in Kienbock's disease: 175176systematic review. J Hand Surg Am 2010; 35:359-367 e5. 1774. Amadio PC, Hanssen A D, Berquist TH. The genesis of Kienbock's disease: 178evaluation of a case by magnetic resonance imaging. J Hand Surg Am 1987; 17912:1044-1049. 180 5. Imaeda T, Nakamura R, Miura T, Makino N. Magnetic resonance imaging in Kienbock's disease. J Hand Surg Br 1992; 17:12-19. 181 1826. Trumble TE, Irving J. Histologic and magnetic resonance imaging correlations in Kienbock's disease. J Hand Surg Am 1990; 15:879-884. 1831847. Desser TS, McCarthy S, Trumble T. Scaphoid fractures and Kienbock's disease 185of the lunate: MR imaging with histopathologic correlation. Magn Reson 186Imaging 1990; 8:357-361. 8. Hashizume H, Asahara H, Nishida K, Inoue H, Konishiike T. Histopathology of 187 188 Kienbock's disease. Correlation with magnetic resonance and other imaging techniques. J Hand Surg Br 1996; 21:89-93. 189 1909. Schmitt R, Krimmer H. Osteonecrosis of the hand skeleton. In: Schmitt R, Lanz U, eds. Diagnostic Imaging of the Hand. 1st end. Stuttgart, New 191 York: Georg Thieme Verlag; 2007; 351-364. 192Schmitt R, Christopoulos G, Kalb K, Coblenz G, Frohner S, Brunner H, 193 10. 194 Krimmer H, Lanz U. Differential diagnosis of the signal-compromised lunate in

195 MRI. Rofo 2005; 17: 358-366.

- 196 11. Ueba Y, Nosaka K, Seto Y, Ikeda N, Nakamura T. An operative procedure for
  197 advanced Kienbock's disease. Excision of the lunate and subsequent
  198 replacement with a tendon-ball implant. J Orthop Sci 1999; 4:207-215.
- 19912.Graner O, Lopes EI, Carvalho BC, Atlas S. Arthrodesis of the carpal bones in 200the treatment of Kienbock's disease, painful ununited fractures of the 201navicular and lunate bones with avascular necrosis, and old 202fracture-dislocations of carpal bones. J Bone Joint Surg Am 1966; 48: 767-774.
- 13. Takase K, Imakiire A. Lunate excision, capitate osteotomy, and intercarpal
  arthrodesis for advanced Kienbock disease. Long-term follow-up. J Bone Joint
  Surg Am 2001; 83: 177-183.
- 14. Tanaka T, Yoshioka H, Ueno T, Shindo M, Ochiai N. Comparison between
  high-resolution MRI with a microscopy coil and arthroscopy in triangular
  fibrocartilage complex injury. J Hand Surg Am 2006; 31: 1308-1314.
- 209 15. Yoshioka H, Ueno T, Tanaka T, Kujiraoka Y, Shindo M, Takahashi N, Nishiura
  210 Y, Ochiai N, Saida Y. High-resolution MR imaging of the elbow using a
  211 microscopy surface coil and a clinical 1.5 T MR machine: preliminary results.
  212 Skeletal Radiol 2004; 33: 265-271.
- 213 16. Schmitt R, Heinze A, Fellner F, Obletter N, Struhn R, Bautz W. Imaging and
  214 staging of avascular osteonecroses at the wrist and hand. Eur J Radiol 1997;
  215 25: 92-103.

#### 217 Figure legends

218 Figure 1. Whole lunate with a schema of the 8 coronal slices scanned using MRI.

219 Figure 2. MRI analysis of each patient. Sagittal diagrams include images taken from

220 the central part of the coronal view.

221 Figure 3. Pre-surgical PDW images (a–h) and FFE images (i–p) and HE stained sections

(q-x) (x 12.5) taken from the dorsal to palmar side of the lunate from a 21-year-old
left-handed woman that underwent a Graner surgical procedure for Kienböck disease
(stage 3b).

225Figure 4. Representative slice levels (taken from Fig. 2c, k, s) and correlating histology. Within the solid outline (upper row), the region appeared nearly normal 226227histopathologically because we could observe trabecular structures and fatty marrow (a). 228This region also exhibited high intensity PDW images and moderate intensity FFE 229images and was equal to the signal of the normal osseous tissue in the MRI. Conversely, 230within the dotted outline (upper row), this region contained fibrous granular tissue and 231blood vessels, and no fatty marrow or osteocyte nuclei were observed histopathologically 232(b). (a) A high magnification image of the squared encircled area in (c, k and s). 233Osteocyte nuclei, fatty marrow, and blood vessels are present within the vitalized focal 234area of the solid line. (b) Fibrous granular tissues and blood vessels are present, 235whereas there is an absence of fatty marrow within the dotted line.

236

237 Table 1. MRI and histopathological analysis of each patient.

Table 2. Correlation of the histopathology with the MRI scans: (+), presence; (±),
discordance; (-), absence.

Example 241 Figure 1.

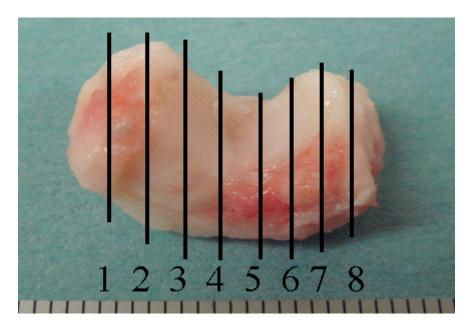

# Example 244 Figure 2.

Patient	MRI finding					
	PI	DW	FFE			
		sagittal diagram		sagittal diagram		
1	normal or partial slightly low (dorsal 1/3 and volar 1/3), low (central 1/3)		normal (dorsal 1/3 and volar 1/4), low (another central part)			
2	normal (dorsal1/2), low (volar1/2)	3	normal (dorsal1/2), low (volar1/2)			
3	normal (dorsal1/4 and volar-ulnar sides), low(dorsal 1/4 to volar-radial sides)		high (dorsal1/3 and volar-ulnar sides), low (dorsal 1/3 to volar-radial sides)	9		
4	all slices are slightly low		all slices are high and low (diffuse or partial)			
5	low (volar1/4), another slices are slightly low		normal (dorsal 1/3), high(diffuse or partial)(center to volar side)			
6	normal or partially slight low (dorsal 1/3 and volar 1/3), low (central 1/3)		high (dorsal3/4), normal (volar 1/4)			
Normal	hyperintense signal	$\bigcirc$	intermediate signal			

# 247 Figure 3.

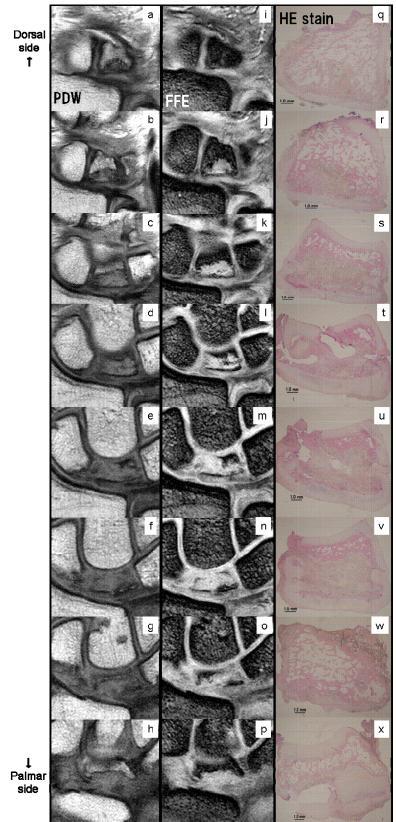

# Equation 250 Figure 4.

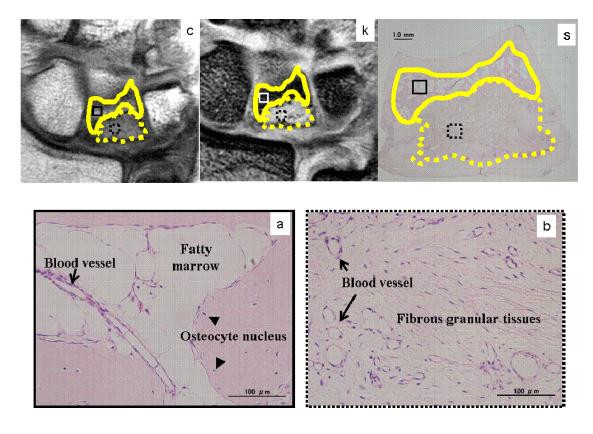

253 Table 1.

Patient	Gender	Age	X−ray finding	Histopathlogical finding			MRI finding	
				Empty lacunae	Fatty marrow	Blood vessel	PDW	FFE
1	F	65	segmentation and comminuted fracture at central 1/3	partially presence (central 1/3), a few (dorsal 1/3 and volar 1/3)	absence (central 1/3), partially presence (dorsal 1/3 and volar 1/3)	partially presence in all slices	normal or partial slightly low (dorsal 1/3 and volar 1/3), low (central 1/3)	normal (dorsal 1/3 and volar 1/4), low (another central part)
2	М	24	segmentation at volar 1/3	presence (dorsal1/3), absence (volar2/3)	presence (dorsal1/3), absence (volar2/3)	presence (dorsal1/3), absence (volar2/3)	normal (dorsal1/2), low (volar1/2)	normal (dorsal1/2), low (volar1/2)
3	М	21	severe collapse, especially radial side	partially presence in all slices	partial presence (dorsal1/4 and volar- ulnar side)	partially presence in all slices	normal (dorsal1/4 and volar–ulnar sides), low(dorsal 1/4 to volar–radial sides)	high (dorsal1/3 and volar-ulnar sides), low (dorsal 1/3 to volar-radial sides)
4	М	33	segmentation(+) colonal and sagittal plane on center	partially presence in all slices	partially presence (dorsal 1/3), absence (central to volar 1/3)	partially presence in all slices	all slices are slightly low	all slices are high and low (diffuse or partial)
5	F	64	segmentation at volar 1/3	presence (dorsal2/3), absence (volar1/3)	absence in all slices	dorsal2/3 is absence, volar1/3 is presence	low (volar1/4), another slices are slightly low	normal (dorsal 1/3) high(diffuse or partial)(center to volar side)
6	F	21	segmentation and comminuted fracture at volar 1/3	partially presence (central 1/3), a few (dorsal 1/3 and volar 1/3)	absence (central 1/3), partially presence (dorsal 1/3 and volar 1/3)	partially presence in all slices	normal or partially slight low (dorsal 1/3 and volar 1/3), low (central 1/3)	high (dorsal3/4), normal (volar 1/4)
١	Normal		screlotic change (-) collapse (-) segmentation(+)	absence	presence	presence	hyperintense signal	intermediate signa

### 256 Table 2.

		Histoj			
MRI f	ïnding	Osteocyte nucleus	Fatty marrow	Blood vessel	osteonecrosis
	intermediate	+	+	+	-
PDW image	slightly low	-	-	±	+
	low	-	-	±	+
	high	±	±	±	±
FFE image	intermediate	+	+	+	-
	low	±	±	±	±

260 Abstract

Purpose Diagnosis and treatment remain controversial for Kienböck disease. A few reports have correlated magnetic resonance imaging (MRI), which is essential for early diagnosis, and histopathology of Kienböck biopsy specimens, but histopathological correlations of whole lunate bones or histological slices compared with MRI images are lacking. The purpose of this study was to compare pre-surgical MRI scans taken with a 47-mm microscopy surface coil with corresponding histological slices of Kienböck diseased lunates.

Materials and methods Extirpated whole lunates were harvested at the time of surgery from 6 patients with Kienböck disease (stage 3b) undergoing tendon-ball replacement or a Graner surgical procedure. Paraffin-embedded, coronally sectioned specimens were stained with hematoxylin-eosin and compared with pre-surgical coronal scans using MRI with a 47-mm microscopy surface coil.

273Towards the center of the lunates, the signal intensity in the proton-density Results 274weighted (PDW) images was reduced, whereas the dorsal and palmar sides of the 275lunates exhibited no changes in intensity. In correlation, histopathological findings 276revealed strongly disrupted trabeculae toward the center of the lunates and intact 277trabeculae in the dorsal side of the lunates. Likewise, the necrotic and vitalized bone 278exhibited low and high signal intensities, respectively, in the PDW images; however, in 279the fast-field echo (FFE) images, there were no correlations with the histopathological 280observations.

281 **Conclusions** MRI (PDW images, but not FFE images) using a 47-mm microscopy coil 282 reflected the extent and localization of the necrotic area in Kienböck diseased lunates, 283 as evidenced by comparison with histological analyses of the lunate specimens.